APPARATO GENITALE MASCHILE (sezione laterale, in erezione)



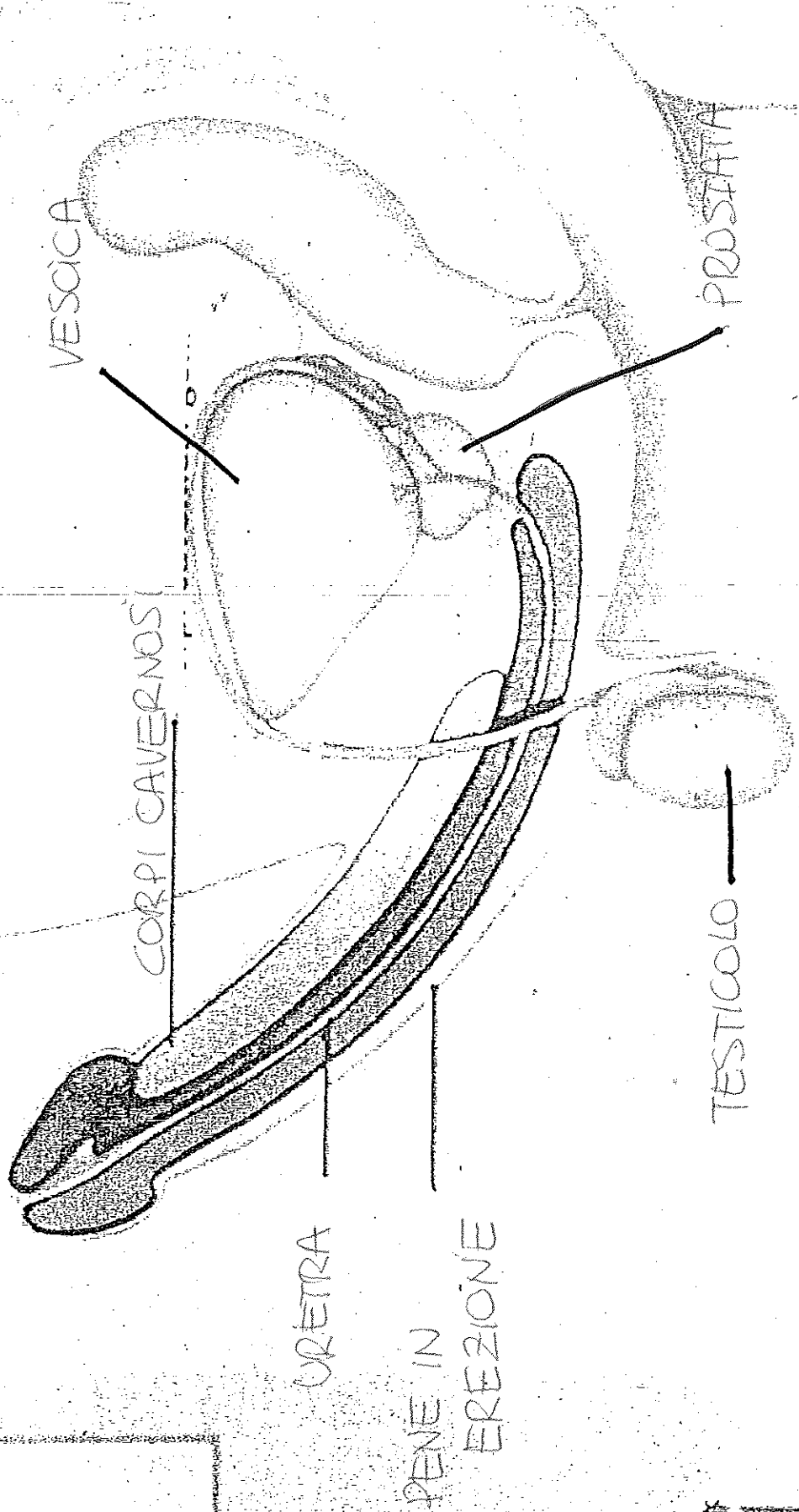

VESICA

CORPI CAVERNOSI

URETRA

PENE IN EREZIONE

TESTICOLO

PROSTATI



APPARATO GENITALE MASCHILE (sezione laterale,
in erezione)

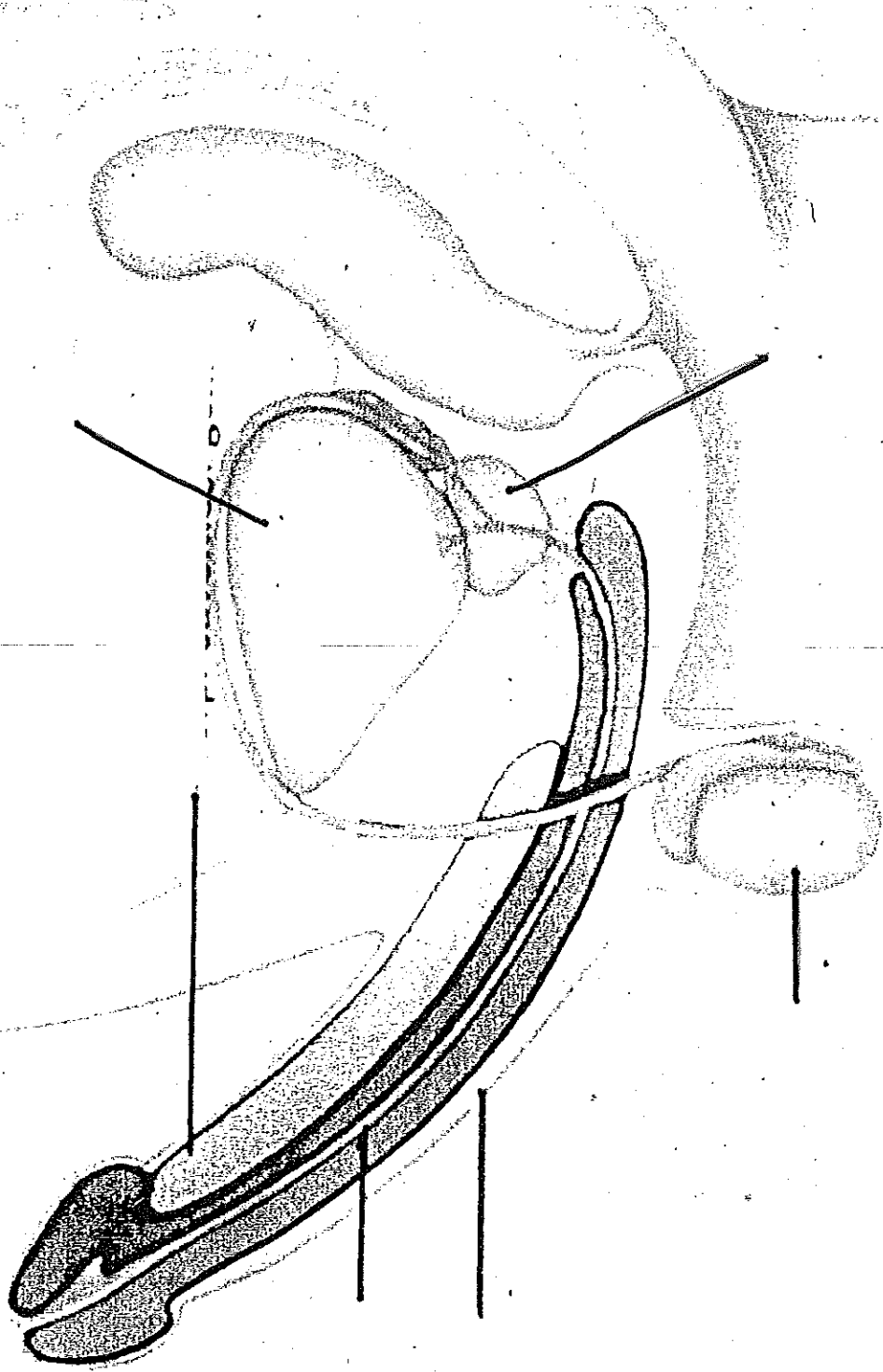

L'APPARATO GENITALE FEMMINILE (sezione frontale)



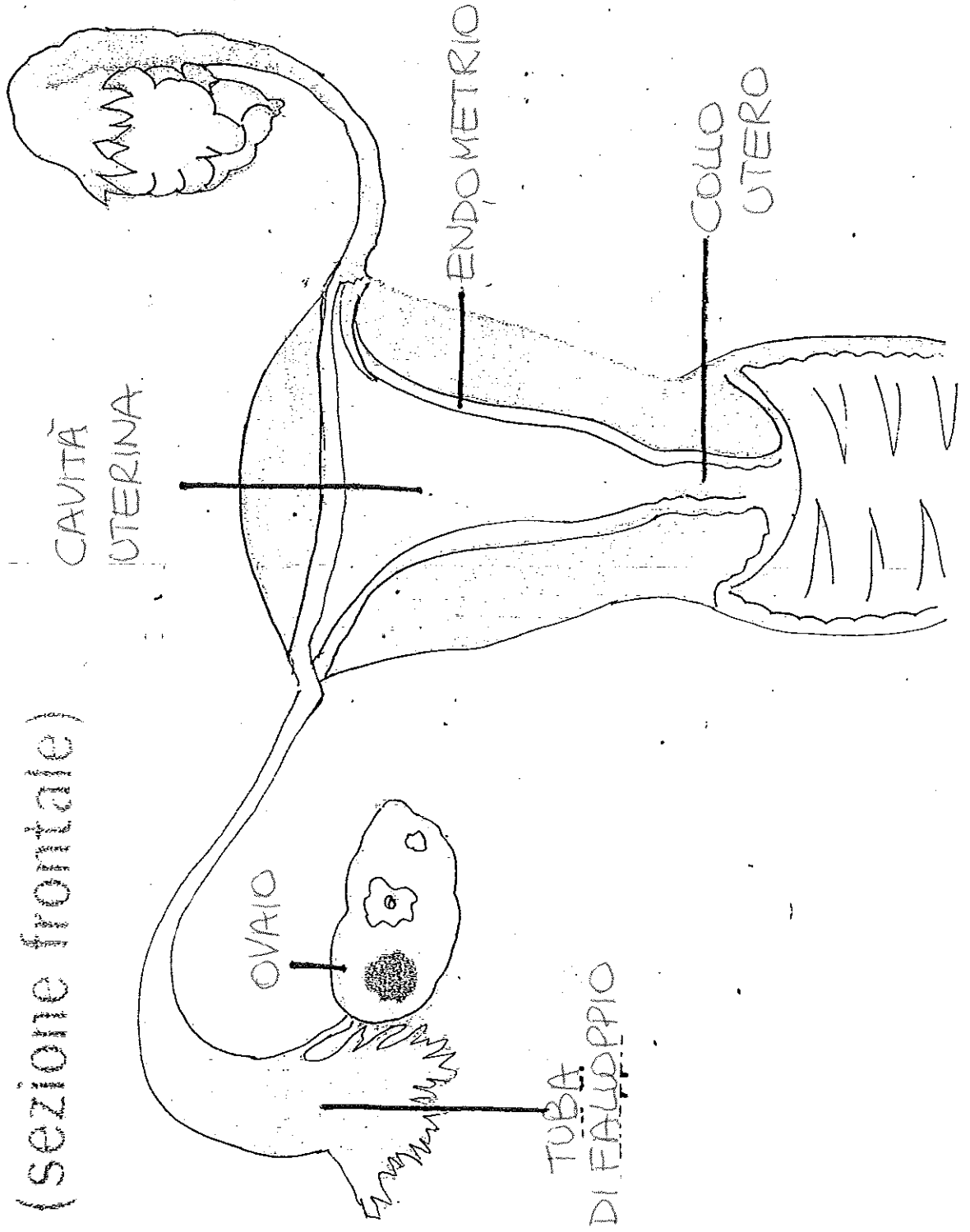

L'APPARATO GENITALE FEMMINILE

(sezione frontale)

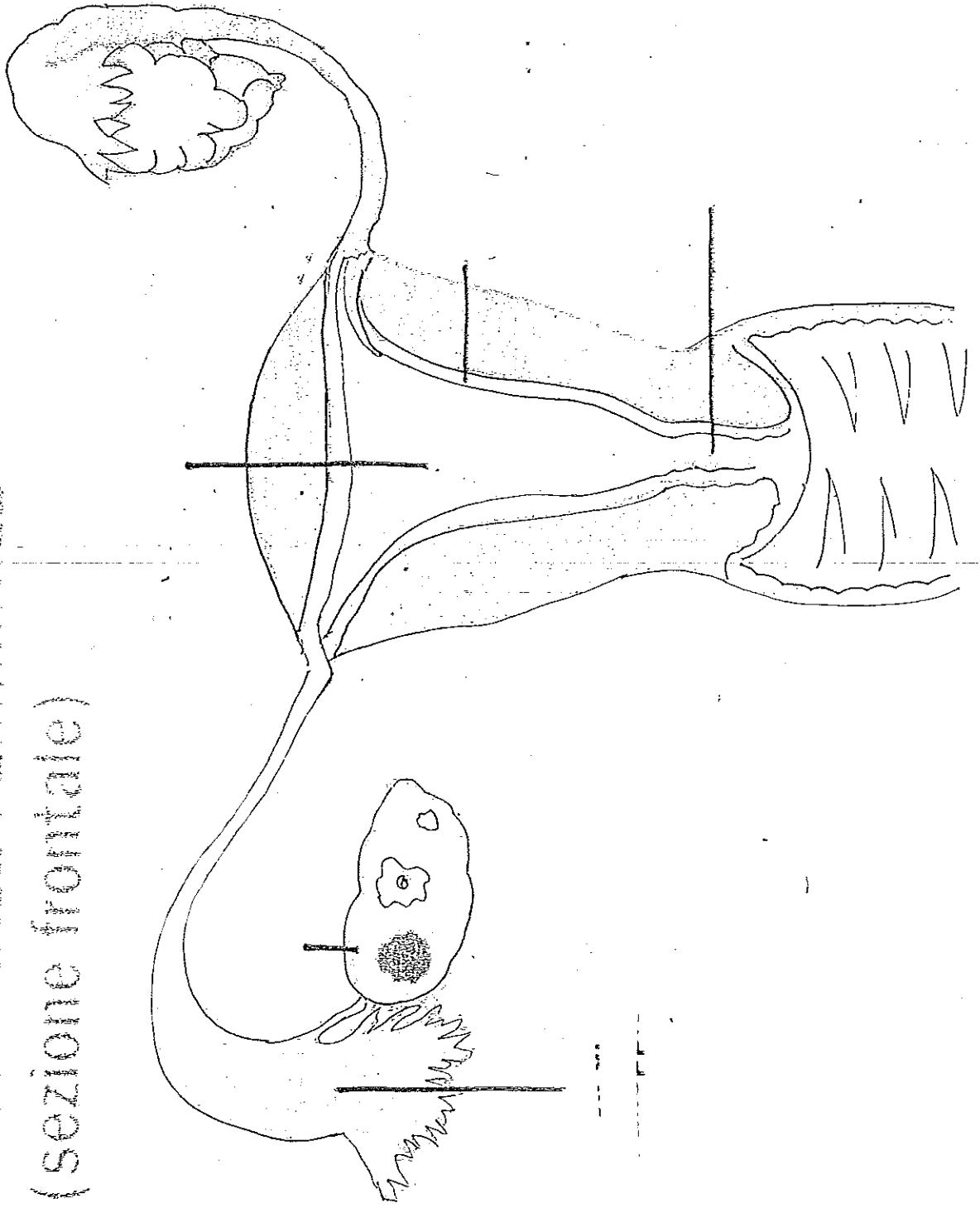

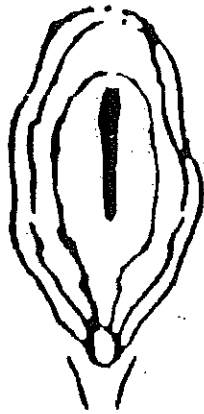

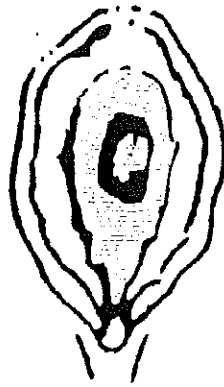

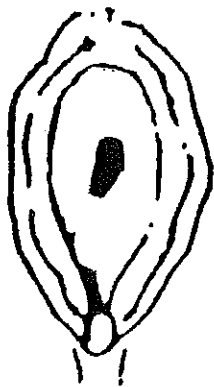

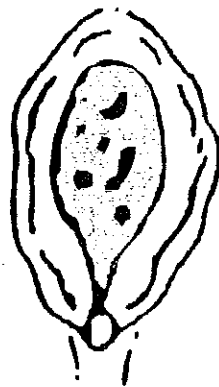

VARIE TIPOLOGIE DI IMENE



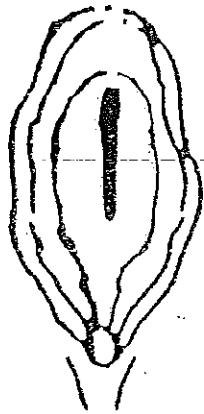

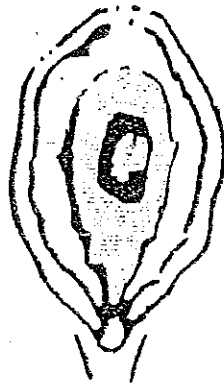

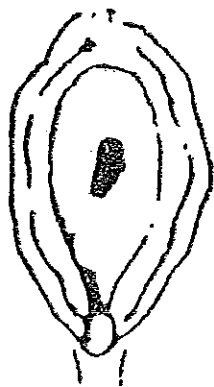

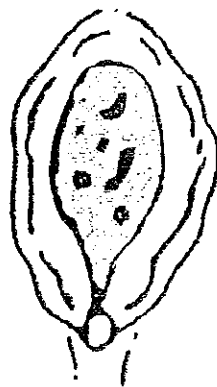

GLI ORGANI GENITALI ESTERNI FEMMINILI



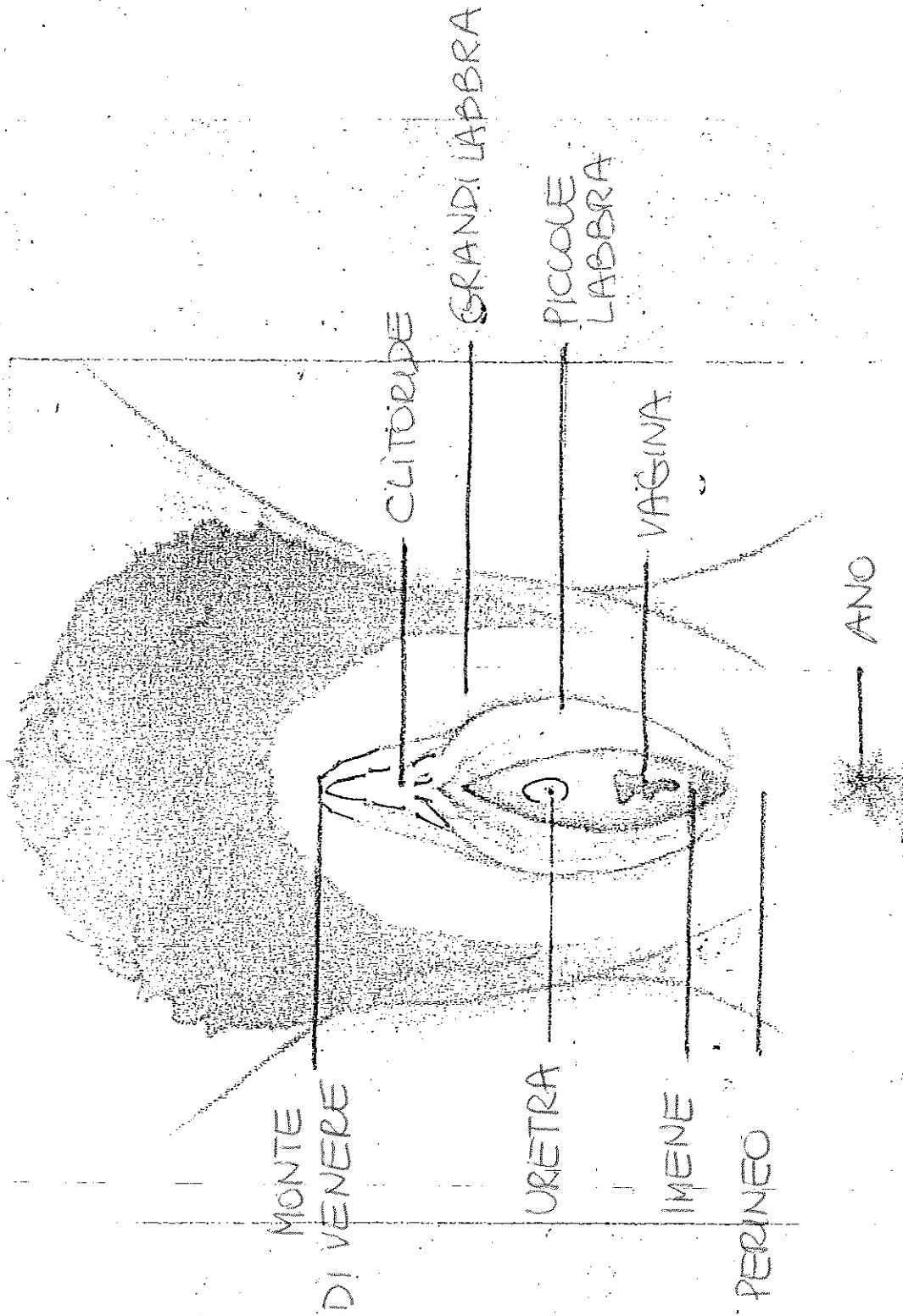

GLI ORGANI GENITALI ESTERNI FEMMINILI



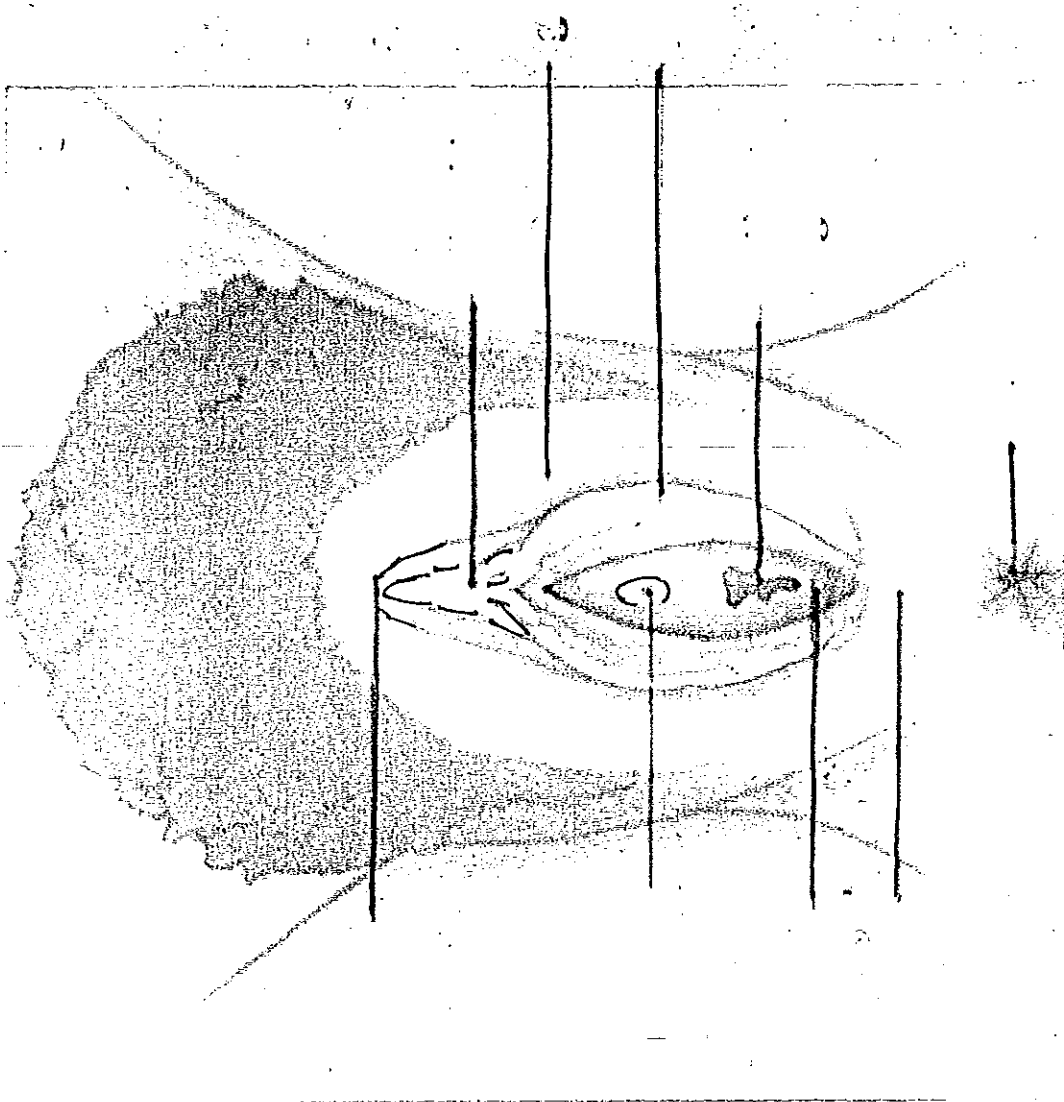

GLI ORGANI GENITALI ESTERNI MASCHILI



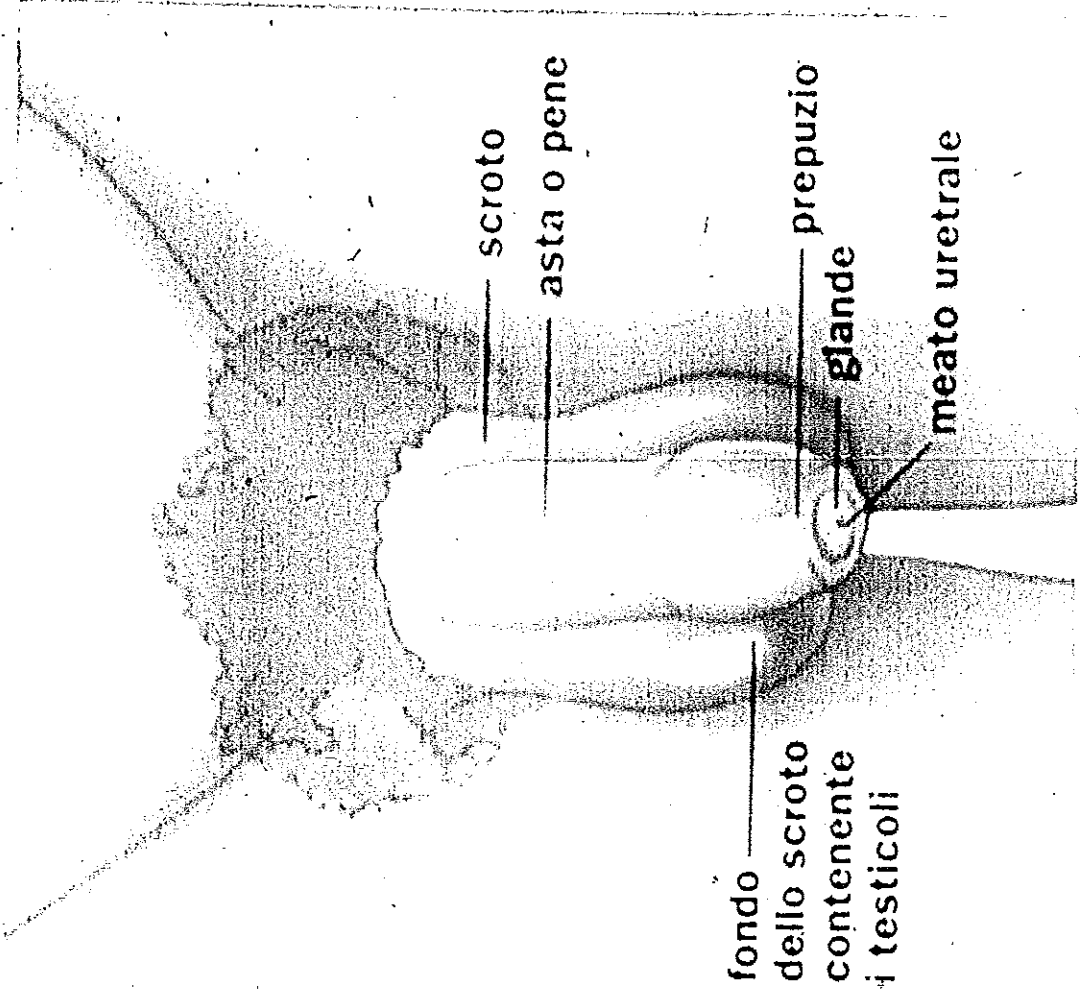

GLI ORGANI GENITALI ESTERNI MASCHILI

